THE MAJOR CORONARY ARTERIES



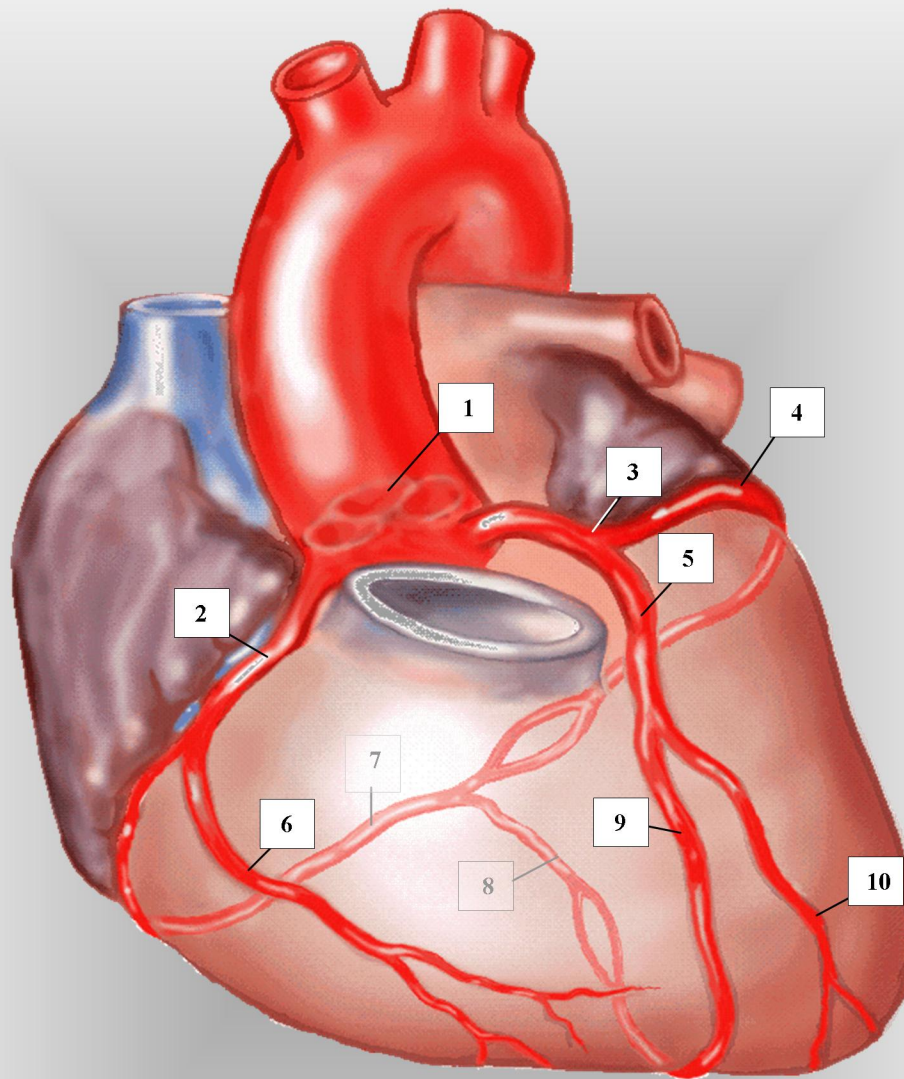

1. aortic root
2. right coronary artery (RCA)
3. left main coronary artery (LMCA)
4. left posterior circumflex coronary artery (LCX)
5. left anterior descending coronary artery (LAD)
6. right acute marginal branch of RCA
7. right marginal branch of RCA
8. posterior descending branch of RCA (feeds posterior septum)
9. distal left anterior descending branch
10. diagonal branch of LAD