# ARTERIES OF THE UPPER ABDOMEN & PELVIS



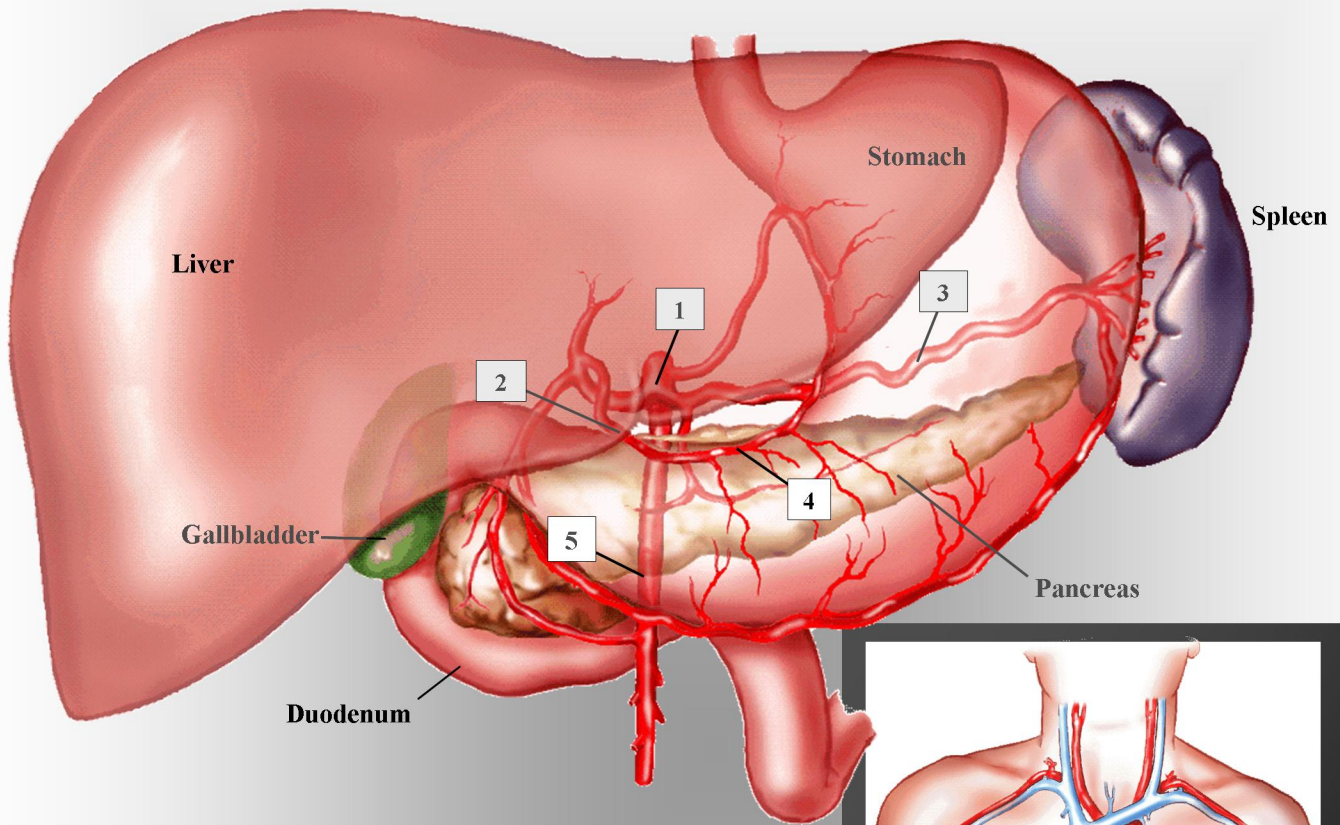

1. celiac artery (celiac axis)
2. hepatic artery
3. splenic artery
4. gastric artery
5. superior mesenteric artery

