ABDOMINAL AND MALE PELVIC ANATOMY



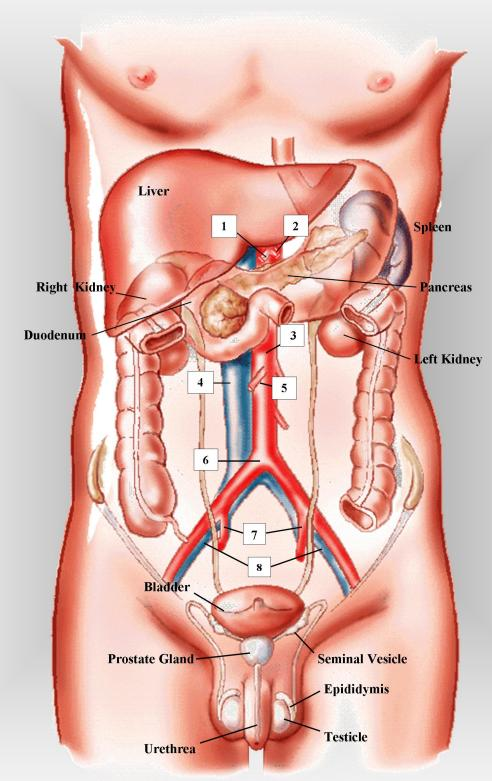

- 1. hepatic artery (from the celiac artery)
- 2. splenic artery (from the celiac artery)
- 3. abdominal aorta
- 4. inferior vena cava
- 5. inferior mesenteric artery
- 6. aortoiliac bifurcation (gives rise to external iliac arteries)
- 7. internal iliac arteries
- 8. common iliac veins